



# Local hepatic immune response in rats during primary infection with *Fasciola hepatica*

O. Tliba, Pierre Sibille, C. Boulard, A. Chauvin

## ► To cite this version:

O. Tliba, Pierre Sibille, C. Boulard, A. Chauvin. Local hepatic immune response in rats during primary infection with *Fasciola hepatica*. *Parasite*, 2000, 7 (1), pp.9-18. 10.1051/parasite/2000071009 . hal-02696964

**HAL Id: hal-02696964**

**<https://hal.inrae.fr/hal-02696964>**

Submitted on 1 Jun 2020

**HAL** is a multi-disciplinary open access archive for the deposit and dissemination of scientific research documents, whether they are published or not. The documents may come from teaching and research institutions in France or abroad, or from public or private research centers.

L'archive ouverte pluridisciplinaire **HAL**, est destinée au dépôt et à la diffusion de documents scientifiques de niveau recherche, publiés ou non, émanant des établissements d'enseignement et de recherche français ou étrangers, des laboratoires publics ou privés.



Distributed under a Creative Commons Attribution 4.0 International License

## LOCAL HEPATIC IMMUNE RESPONSE IN RATS DURING PRIMARY INFECTION WITH *FASCIOLA HEPATICA*

TLIBA O.\*, SIBILLE P.\*, BOULARD C.\* & CHAUVIN A.\*\*

### Summary :

The distribution of lymphocyte subpopulations (TCD4<sup>+</sup>, TCD8<sup>+</sup>, TCD43<sup>+</sup> and Ig<sup>+</sup> cells), macrophages and eosinophils were analysed in the inflammatory infiltrates associated with hepatic lesions and in hepatic lymph nodes (HLN) from rats experimentally infected with *F. hepatica* and necropsied 1, 2, 3, 4, 6 and 8 week post infection (WPI). We also investigated the fixation of immunoglobulin isotypes on migrating flukes in the liver. As early as 1WPI, portal tract areas surrounding migratory tunnels were infiltrated with immune and inflammatory cells. The dominant cells were eosinophils and to lesser extent, macrophages and lymphocytes (TCD4<sup>+</sup>, TCD8<sup>+</sup> and B). Most of the inflammatory and immune cells reached the posterior part of flukes, whereas in front of the parasites these cells were fewer in number. Except for eosinophils, no immune cells penetrated through granuloma consisting of hepatic necrotic cells. As early as 1WPI, IgM could be detected in the liver, and to a lesser extent IgA, IgG<sub>2a</sub> and IgG<sub>2b</sub>. At 2WPI, IgE and IgG<sub>1</sub> began being detected. IgG<sub>2c</sub> was detectable at 3WPI. In HLN, we observed numerous microscopic follicles in the cortical zone with proliferation of germinal centres and medullary cords. The protective role of infiltrating cell populations and immunoglobulin isotypes and possible mechanisms of immune evasion by the parasite are discussed.

**KEY WORDS :** *Fasciola hepatica*, rat, lymphocytes, hepatic parenchyma, hepatic lymph node, immunohistochemistry, ADCC.

**MOTS CLÉS :** *Fasciola hepatica*, rat, lymphocytes, parenchyme hépatique, ganglions lymphatiques hépatiques, immunohistochimie, ADCC.

### Résumé : RÉPONSE IMMUNITAIRE HÉPATIQUE LOCALE CHEZ LE RAT INFESTÉ EXPÉRIMENTALEMENT PAR *FASCIOLA HEPATICA*

L'objectif de cette étude était de caractériser la distribution des différentes cellules immunitaires et inflammatoires. Les sous-populations lymphocytaires (TCD4<sup>+</sup>, TCD8<sup>+</sup>, TCD43<sup>+</sup> et les cellules Ig<sup>+</sup>), ainsi que les macrophages et les éosinophiles, associés aux lésions hépatiques et dans les ganglions lymphatiques ont été étudiés chez des rats infestés expérimentalement par *Fasciola hepatica*. Nous avons recherché la fixation des différents isotypes d'immunoglobulines sur les douves en migration et comparé ces résultats avec la réponse humorale systémique. Dès la première semaine post infestation (SPI), les espaces portes hépatiques sont infiltrés par des cellules inflammatoires et immunitaires. Les cellules dominantes sont des éosinophiles et dans une moindre part, des macrophages et des lymphocytes (TCD4<sup>+</sup>, TCD8<sup>+</sup> et B). La plupart de ces cellules n'atteignent que la partie postérieure du parasite, alors qu'elles sont moins nombreuses devant celui-ci. À l'exception des éosinophiles, aucune autre cellule ne pénètre dans le granulome constitué de nombreuses cellules hépatiques nécrotiques. On détecte les IgM dans le foie dès la 1SPI, et avec une moindre intensité les IgA, IgG<sub>2a</sub> et les IgG<sub>2b</sub>. À 2SPI les IgE et les IgG<sub>1</sub> deviennent détectables, et enfin à la 3SPI les IgG<sub>2c</sub>. Au niveau des ganglions lymphatiques hépatiques, nous observons dans la zone corticale plusieurs follicules lymphoïdes microscopiques avec une prolifération des centres germinatifs et des cordons médullaires. Le rôle protecteur des différentes cellules infiltrées et les différents isotypes d'immunoglobulines, et les éventuels mécanismes d'échappement parasitaires vis-à-vis du système immunitaire sont discutés.

## INTRODUCTION

*Fasciola hepatica* is a liver fluke which causes huge economic losses in animal production (sheep and cattle). This parasite can affect a wide range of both domestic and wild species as well as human beings. The immune response and resistance to infection or re-infection are quite variable in different

hosts: sheep, rabbits, mice and goats are very sensitive, whereas rats and cattle can develop partial resistance.

After infection, *F. hepatica* migrates in its host hepatic parenchyma from the first week post-infection (WPI) to WPI 8. During this migration period, immune responses against the parasite in natural (cattle, sheep) or experimental (rat) hosts have been widely studied (Oldham *et al.*, 1985; Chauvin *et al.*, 1995; Poitou *et al.*, 1993). In rats infected with *F. hepatica*, Oldham *et al.* (1985) observed a proliferative response of spleen lymphocytes to the fluke antigens which was detectable during the early phase of the infection. Poitou *et al.* (1992) described, in infected rats, a similar response of peripheral blood lymphocytes, splenocytes and thymocytes to mitogens such as Concanavalin A and Pokeweed and to *F. hepatica* antigens following infec-

\* Unité d'Immunopathologie des Maladies Parasitaires, INRA, 37380 Nouzilly, France.

\*\* Unité associée INRA/ENVN Interactions hôte-parasite-milieu, École Nationale Vétérinaire de Nantes, BP 40706, 44307 Nantes Cedex 03, France.

Correspondence: Omar Tliba.

Tel.: 02 47 42 77 61 – Fax: 02 47 42 77 74 – E-mail: [tliba@tours.inra.fr](mailto:tliba@tours.inra.fr)

tion with *F. hepatica*. In addition, humoral response and in particular specific immunoglobulin isotypes have been described in a number of natural or experimental hosts such as Rat (Poitou *et al.*, 1992), Man (Pailler *et al.*, 1990) and Sheep (Chauvin *et al.*, 1995). The local immune response in the area surrounding young flukes during migration through the liver which may play a role in resistance mechanisms has been explored less. Chauvin *et al.*, (1996) showed that the migratory tunnels produced by juvenile flukes in sheep liver appeared as focal areas of necrosis surrounded by infiltrating inflammatory cells, in particular numerous macrophages, eosinophils and OvCD4<sup>+</sup> lymphocytes. Moreover, during chronic infection and re-infection in sheep, the number of CD8<sup>+</sup> lymphocytes became greater than that of CD4<sup>+</sup> (Meeusen *et al.*, 1995). However, local immune cellular and humoral responses have not been studied in hepatic lesions and hepatic lymph nodes (HLN) of less susceptible hosts such as cattle or rats.

The aim of the present study was to describe, in rats, the localisation and kinetics of cellular responses (macrophages, eosinophils, lymphocyte subpopulations) and humoral responses (IgM, IgG subclasses, IgA and IgE) between WPI 1 and WPI 8 in the areas surrounding juvenile flukes and in the surrounding hepatic parenchyma. The immune response in HLN was also explored.

## MATERIALS AND METHODS

### EXPERIMENTAL DESIGN

Wistar male rats (Iffa Credo, Arbresle, France) approximately 13 weeks old were used.

In this protocol, eight groups of two rats which were infected orally with 50 metacercariae, and one group of 12 rats (uninfected animals) were killed at regular intervals after infection. Group G1, G2, G3, G4, G6 and G8 were killed at 1, 2, 3, 4, 6 and 8 WPI, respectively. Two animals in the control group were necropsied at 0, 1, 2, 3, 4, 6 and 8 WPI. Dose effect was studied: G1.1, G1.2 and G1.3 were infected with 50, 100 and 200 metacercariae respectively.

### NECROPSY AND HISTOLOGICAL PREPARATION

Rats were killed by chloroform inhalation. The livers and HLN were immediately removed. Several 1 cm<sup>3</sup> samples of liver or HLN were dissected from the macroscopically visible lesions in each rat or from the control rat, embedded in OCT compound (Tissue-tek; Miles, USA) and rapidly immersed in isopentane cooled with dry ice. All samples were stored at -80°C until further processing. For each animal, 7-8 µm thick sec-

tions of six to ten liver samples and one HLN sample were serially sectioned using a cryostat (Rua, France), and air-dried overnight.

### STAINING

Eosinophils and macrophages were identified on hemalun-eosin (HE) or May-Grünwald Giemsa (MGG) stained sections. Lymphocyte subpopulations and different immunoglobulin subclasses were characterised by immunohistochemistry with IgG1 mouse monoclonal antibodies (Mabs). All primary Mabs were purchased from Serotec (Argène Varilhes, France). Pan-T lymphocytes (CD43<sup>+</sup> cells), TCD4<sup>+</sup> lymphocytes, TCD8<sup>+</sup> lymphocytes and macrophages were identified using Mab W3/13 (1:50), Mab W3/25 (1:75), Mab OX-8 (1:30) and Mab ED2 (1:800) respectively. For the isotypes of immunoglobulins IgM, IgE, IgA, IgG<sub>1</sub>, IgG<sub>2a</sub>, IgG<sub>2b</sub> and IgG<sub>2c</sub> we used, respectively, Mab MARM-4 (1:3000), Mab MARE-1 (1:400), Mab MARA-1 (1:400), Mab MARGE 1-2 (1:800), Mab MARGE 2-A61 (1:800), Mab MARG 2b-8 (1:800), and Mab MARGE 2c5 (1:400).

For immunohistochemical staining, we used the technique previously described by Cordell *et al.*, (1984), modified by Pepin *et al.*, (1992). Tissue sections were fixed in acetone at -20°C for 10 min, air dried for 20 min and rehydrated for 15 min with Tris-buffered saline (TBS, 0.05 M Tris, 0.15 M NaCl, pH 7.6). Sections were incubated with Mab for 30 min in a humid chamber. After three washes in TBS, sections were covered with a 1:100 dilution of rabbit anti-mouse Igs (depleted on rat Igs) (Dako, Denmark) for 30 min in a humid chamber. After washing three times in TBS, they were incubated with a 1:100 dilution of APAAP complex (soluble complexes of calf intestinal Alkaline Phosphatase and Mouse monoclonal Anti-Alkaline Phosphatase (Dako)) for 30 min in a humid chamber. After washing twice in TBS and twice in Tris HCl 0.1 M pH 8.2, the slides were stained with the filtered substrate: 20 mg Naphtol AS-TR phosphate (Sigma, Saint-Louis, USA), 2 ml dimethylformamide (Prolabo), 30 µg levamisole (Sigma), 100 ml Tris-HCl 0.1 M pH 8.2 and 100 mg Fast Red TR salt (Sigma) for 20 min. Slides were washed in water for 10 min, counterstained with hematoxylin (Sigma) for 30 to 60 s and mounted in glycerol gelatine.

## RESULTS

### HEPATIC PARENCHYMA

#### Lesion description

At necropsy, there were no appreciable lesions in the livers of control animals, neither macroscopically nor microscopically. In infected animals, numerous macroscopic, tortuous migratory path-



ways began to be observed after the second week of infection. In groups G6 and G8, the livers presented irregular surfaces, with nodular and pale areas. The main bile duct appeared to be enlarged, wide and with flukes inside.

Microscopically, six juvenile flukes were observed in the hepatic parenchyma (in two animals at 1 WPI, in one animal at 2 WPI, in one animal at 3 WPI and in two animals at 4 WPI (Fig. 1*a*)). The most striking feature of the hepatic parenchyma concerned the numerous migratory tunnels formed by juvenile flukes (Figs. 1*b* and 1*c*). Eosinophils invaded the center of these pathways (Fig. 1: arrow). They were the predominant cell type among the mononuclear cells, macrophages and neutrophils which accumulated near the necrotic hepatocytes. At 3 WPI we observed, likewise, pericholangitis and the beginning of periportal fibrosis (Fig. 1*d*). Bands of collagen of variable size linked the migratory tunnels to adjacent structures such as portal triads and hepatic veins. They subdivided the paren-

chyma into a series of regular lobules. At 6 WPI, hyperplastic ductular epithelia associated with proliferating portal areas (Fig 1*d*) were observed. At 8 WPI, eosinophils and other inflammatory and immune cells spread into the surrounding parenchyma. We also observed the formation of batches of bile ductules (Fig. 1*d*). The size of these lesions increased during the infection and resulted in cirrhosis formation.

#### Local cellular response

In control animals, immunohistological staining showed that T lymphocytes and macrophages were distributed homogeneously throughout the hepatic parenchyma (Figs. 2*a*, 2*c*, 2*e*). In infected animals, microscopic examination showed that, as early as 1 WPI, the dominant cells were eosinophils (Fig. 1*b*). At this moment, immune and inflammatory cells and particularly T lymphocytes were found in small numbers in the area surrounding the parasite (Fig. 2*f*). There were fewer macrophages and lymphocytes than eosinophils, and

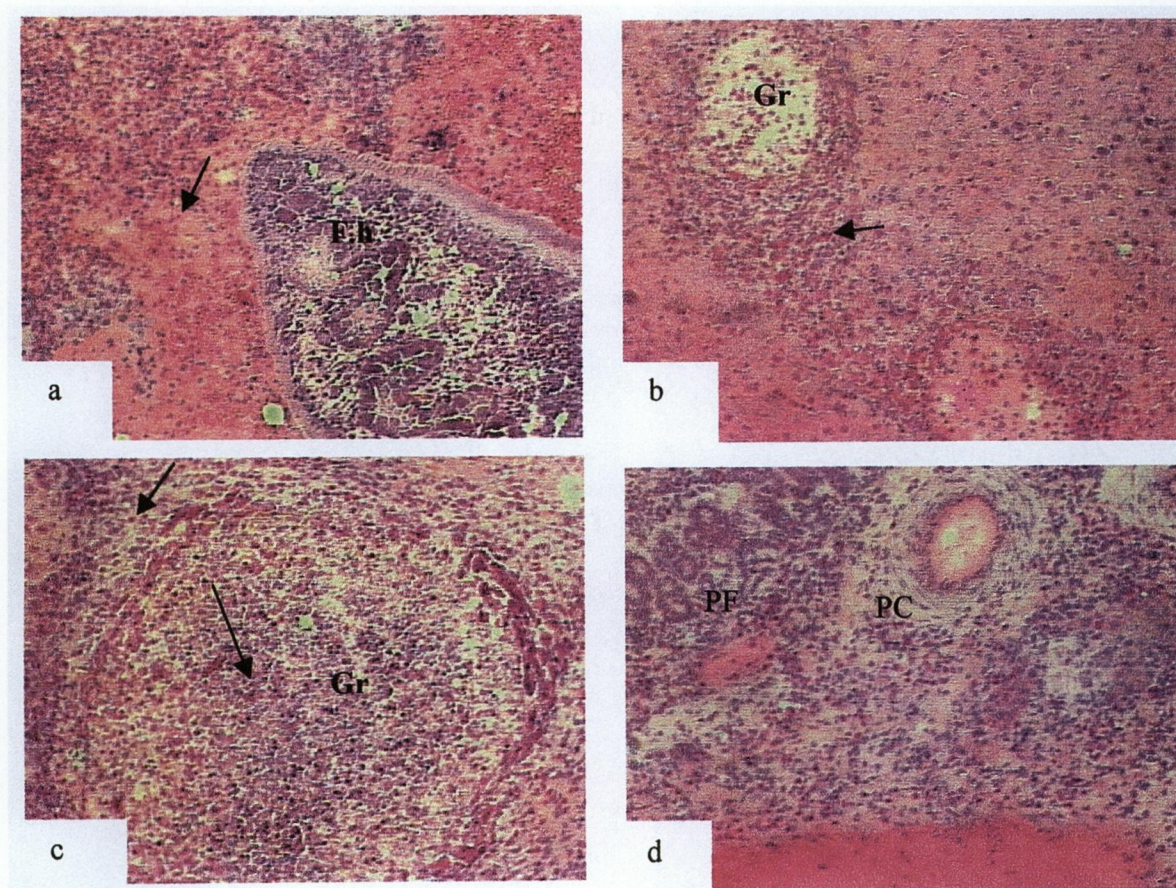

Fig. 1. – Haematoxylin/eosine stained frozen section showing:  
(a) Liver flukes at 4 WPI ( $\times 200$ );  
(b) Granuloma at 1 WPI ( $\times 200$ );  
(c) Granuloma at 4 WPI ( $\times 200$ );  
(d) Hyperplastic ductular epithelium and bile ductules formation at 6 WPI ( $\times 400$ ).  
Gr: granuloma; PC: pericholangitis; PF: periportal fibrosis; Arrow: eosinophils.



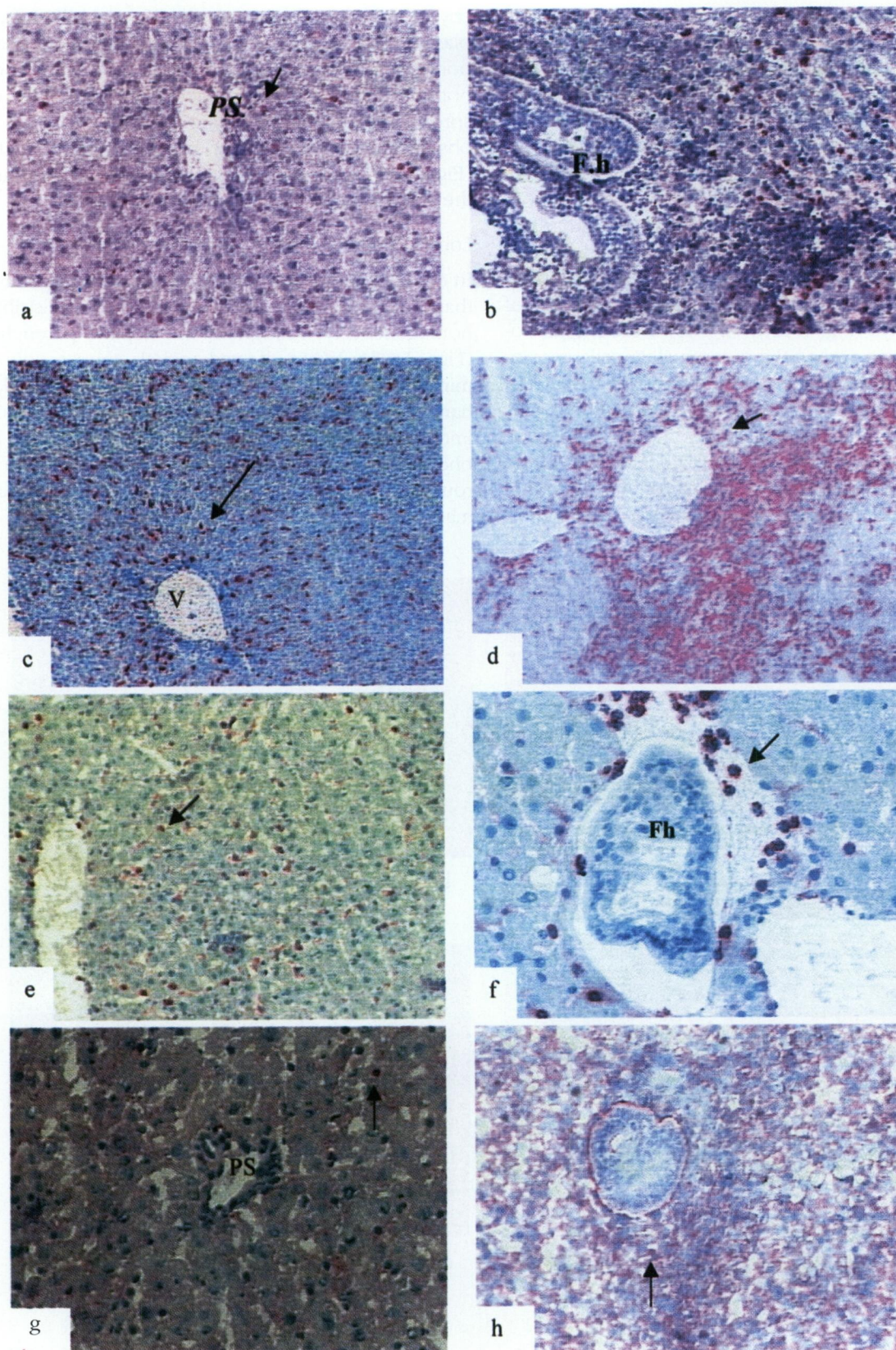

Fig. 2. – Immunohistology staining of frozen sections in hepatic parenchyma showing: (a) TCD8<sup>+</sup> in uninfected control animal (× 200), (b) TCD8<sup>+</sup> at 2 WPI (× 200); (c) macrophage in uninfected control animal (× 100), (d) macrophage at 2 WPI (× 100); (e) TCD43<sup>+</sup> in uninfected control animal (× 200), (f) TCD43<sup>+</sup> at 1 WPI (× 400); (g) IgM in uninfected control animal (× 200), (h) IgM at 1 WPI (× 200). PS: portal space; F.h: *Fasciola hepatica*; V: centrolobular vein.



their number increased clearly at 2 WPI (Figs. 2*d* and 2*b*). As of 2 or 3 WPI, we noted an inflammatory infiltrate surrounding the juvenile flukes (Fig. 2*b*) which is was greater in the posterior part of the flukes. The granuloma was surrounded by an area of infiltrating inflammatory cells, particularly macrophages, lymphocytes (CD4<sup>+</sup>, CD8<sup>+</sup>, CD43<sup>+</sup>), eosinophils and a few neutrophils. We also found these cells in fibrosis. The structure of these granulomatous lesions was similar in all infected rats but their size increased from WPI 1 to WPI 8 (Table I). Some B lymphocytes (IgM<sup>+</sup> cells) were observed in the inflammatory infiltrate in the area surrounding the juvenile flukes (Fig. 2*b*) and in the migratory tunnels. We also noted a decrease in the number of these cells in groups killed at 4, 6 and 8 WPI. Increasing numbers of parasites resulted in an increase in the recruited immune and inflammatory cells (group G1.1-G1.3) except for B cells which remained at a constant frequency.

Cells	TCD43 <sup>+</sup>	TCD4 <sup>+</sup>	TCD8 <sup>+</sup>	Macro- phage	(IgM <sup>+</sup> cells)
Group C	+	+	+	+	+
Group G1	++	++	++	++	++
Group G2	+++	+++	+++	+++	+++
Group G3	+++	+++	+++	+++	+++
Group G4	+++	+++	+++	+++	+
Group G6	+++	+++	+++	+++	+
Group G8	+++	+++	+++	+++	+

Table I. – Cellular immune response in hepatic parenchyma. Number of stained cells per microscope areas was evaluated as follows: –: absence of staining; +: faint staining; ++: medium staining; +++: intense staining).

#### Local humoral response

As early as 1 WPI, IgM could be detected in the liver (Figs. 2*b*), and to a lesser extent IgA, IgG<sub>2a</sub> and IgG<sub>2b</sub>. At 2WPI, IgE (Fig. 3*b*) and IgG<sub>1</sub> began being detected. IgG<sub>2c</sub> appeared at 3 WPI. The amount of detected antibodies (Ab) was directly correlated with the fluke burden.

All immunoglobulin isotypes exhibited a similar distribution. The staining intensity increased from 1 WPI to 8 WPI for IgM, IgA and IgG<sub>1</sub> whereas IgG<sub>2a</sub>, IgG<sub>2b</sub> and IgE had decreased at 8WPI. IgG<sub>2c</sub> started to decrease at 6WPI. The plasma cells were found in the connective tissue or in the damaged parts of the liver. They were observed in the inflammatory infiltrate, in the granuloma lesions, in the area surrounding the parasites (Figs. 2*b*, 3*d* and 3*b*), in the portal tract and in the fibrotic strands (Fig. 3*f*). The tegument of juvenile flukes was covered by immunoglobulins of all isotypes except for IgE (Figs. 2*b*, 3*d*, 3*b*). The parasite caeca were also labelled but with less intensity than

the tegument. We also noted that most of the IgE antibodies were bound to eosinophils (Fig. 3*b*).

#### HEPATIC LYMPH NODES

The HLN of infected animals exhibited numerous microscopic follicles in the cortical zone with proliferation of germinal centres and medullary cords (Figs. 4*a*, 4*b*, 4*c*, 4*d*). Hypertrophy of HLN was clearly observed as of 3 WPI.

Immunohistological staining showed that infiltration of immune and inflammatory cells in HLN and in hepatic parenchyma were related, the staining intensity increasing from 1 to 2 WPI, then being maintained throughout the infection. The majority of T lymphocytes (CD43<sup>+</sup>, CD4<sup>+</sup> and CD8<sup>+</sup>) were located in follicles (Figs. 4*c*, 4*d*) and in paracortical areas whereas moderate numbers of these cell subsets were located in the connective tissues of the medulla. Macrophages (ED2<sup>+</sup> cells) were located especially in the follicle zone but also in the paracortical area and the medulla (not shown). B-lymphocytes (IgM<sup>+</sup> cells) were observed in lymphoid follicle centres (Fig. 4*b*). The plasma cells were found on the border of the germinal centres and in large numbers in the medullary cords and the medulla. Numerous eosinophils were also present in the medulla but to a lesser extent than in the hepatic parenchyma. Staining of all immunoglobulin isotypes was generally greater at 2 WPI and remained throughout the infection, except for IgG<sub>2c</sub> which decreased at 6 WPI.

#### DISCUSSION

The hyperplasia of lymphoid follicles and medullary cords of the HLN and the intense infiltration of leukocyte and immune cells in hepatic lesions indicated strong local immune reaction against the parasite.

The cellular response was characterised by extensive inflammatory infiltrate in hepatic lesions in the areas surrounding the parasites and migratory tunnels, and took place at 2 WPI. This infiltrate contained T and B lymphocytes, macrophages and numerous eosinophils. During the first week, the infiltrate was not observed to be in contact with the juvenile flukes, suggesting that, early on in the infection, cellular responses did not reach the parasite. This enabled the parasite to migrate unhindered through the liver tissue. At 2 WPI, most of the immune cells were detected in the hinder part of flukes, whereas there were fewer of these cells in front of the parasite, which is consistent with other studies: in sheep liver, Chauvin *et al.*, (1996) showed juvenile flukes migrating into healthy tissue. This suggests that liver flukes escape from the immune response which is developed behind them.



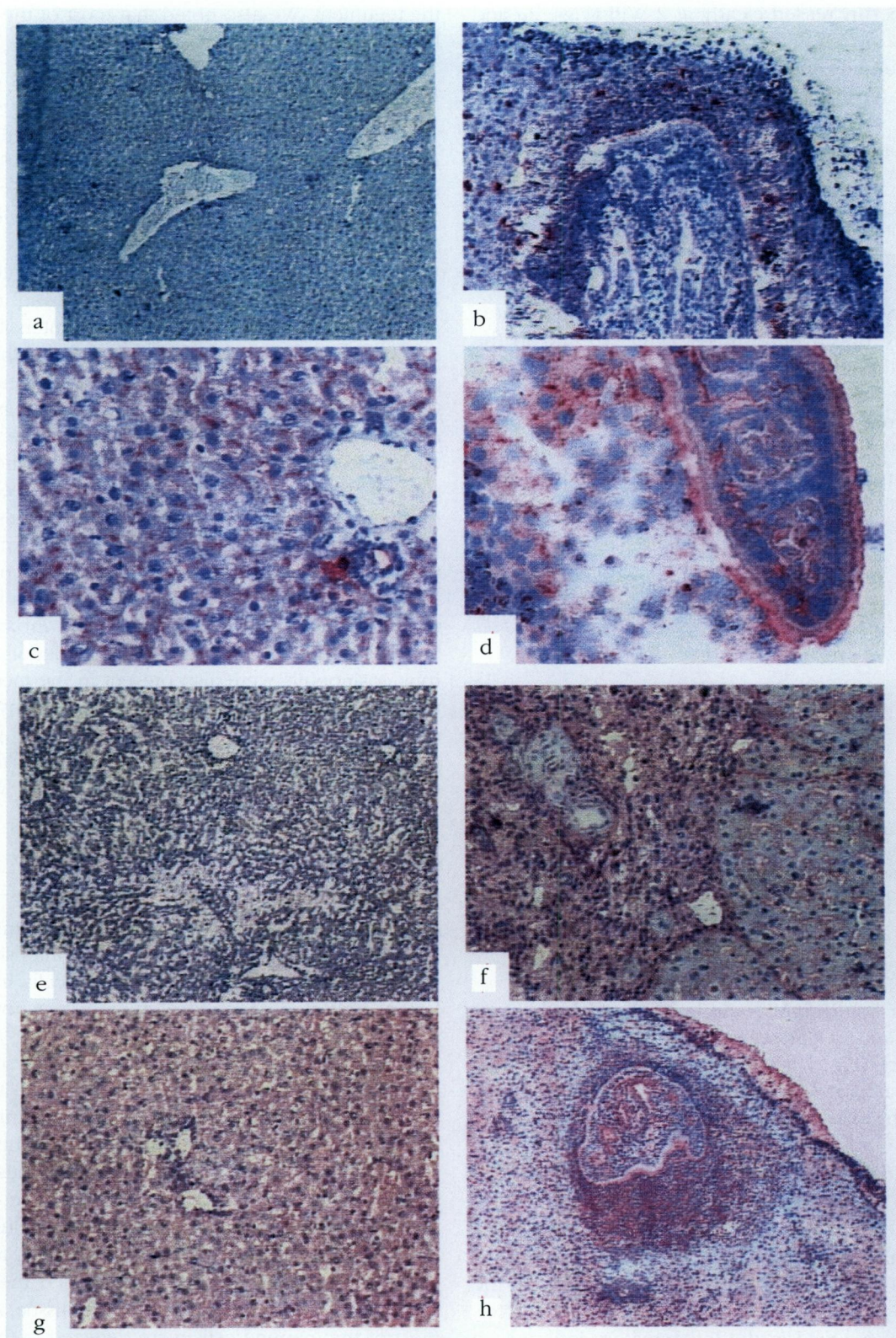

Fig. 3. – Immunohistology of frozen sections in hepatic parenchyma showing:  
 (a) IgE in uninfected control animal ( $\times 100$ ) and (b) at 2 WPI ( $\times 200$ );  
 (c) IgA in uninfected control animal ( $\times 400$ ) and (d) at 4 WPI ( $\times 200$ );  
 (e) IgG<sub>1</sub> in uninfected control animal ( $\times 100$ ) and (f) at 8 WPI ( $\times 200$ );  
 (g) IgG<sub>2a</sub> in uninfected control animal ( $\times 200$ ) and (h) at 2 WPI ( $\times 100$ ).



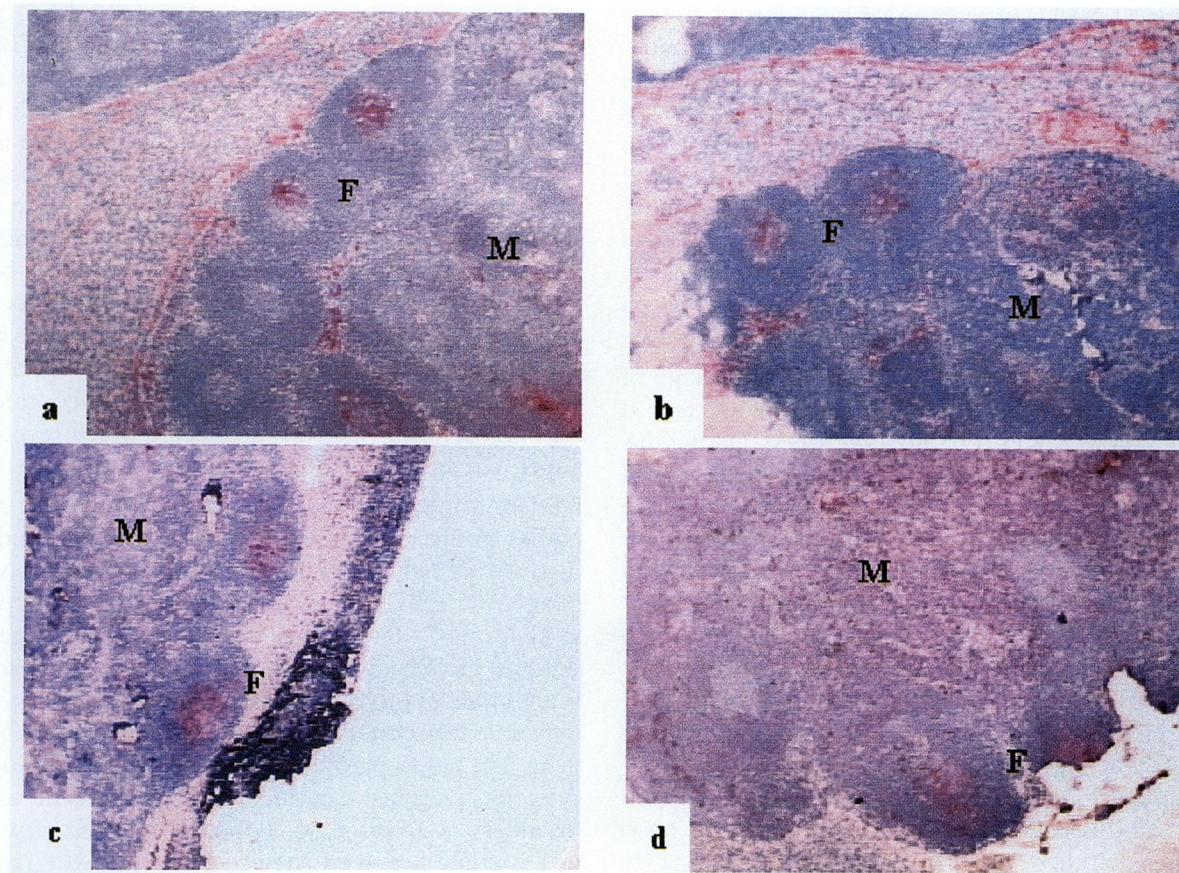

Fig. 4. – Immunohistology of frozen sections in hepatic lymph node: (a) IgA at 2 WPI ( $\times 100$ ); (b) IgM at 2 WPI ( $\times 100$ ); (c) CD8<sup>+</sup> at 2 WPI ( $\times 100$ ); (d) CD43<sup>+</sup> at 2 WPI ( $\times 100$ ). F: follicle; M: medulla.

Granuloma structure could be observed in the migration pathway behind the flukes. This local immune response was characterised by the infiltration of only eosinophils into the granuloma and also around the flukes. Conversely, an increase in T cells, B cells, macrophages and eosinophils was observed in the areas surrounding these migratory tunnels. This cell distribution was similar to the description given by Chauvin *et al.*, (1996) in sheep liver during experimental infection with *F. hepatica*. Baéza *et al.*, (1994) noted an early reduced systemic inflammatory response during the first two weeks in rats infected with *F. hepatica*, suggesting impairment of the host defence mechanisms by the flukes. Moreover, *F. hepatica* may avoid inflammatory responses by means of rapid migration through healthy parenchyma (Chauvin *et al.*, 1996).

The formation of pronounced peri-lobular fibrosis and the presence of large numbers of CD8<sup>+</sup> cells in the fibrotic strands after 8 WPI were features of chronic infection in response to continuous stimulation with antigen. This was confirmed by the persistence of lymphoid follicles in the HLN at 8 WPI. Masake *et al.*,

(1978) showed, in mice experimentally infected with *F. hepatica*, that the regeneration of damaged liver cells was completed two months after infection, although hyperplasia persisted in bile ducts containing flukes. A similar observation was noted in our study; at 8 WPI, except for the lesion areas which turned to cirrhosis, the livers looked healthy, in contrast with the totally damaged livers observed at 4 WPI.

The local cellular response appeared to be dose-dependent. Inflammation intensity increased with parasite burden, indicating that the local immune response was dependent on fluke number. This response increased from 1 WPI to 8 WPI, which may have been due to increasing amounts of released excretion-secretion (ES) antigens and the number and size of lesions in the liver.

Local immune responses may be correlated with systemic immune responses. Poitou *et al.*, (1993) observed a significant increase in numbers of B lymphocytes in the spleen of experimentally infected rats from 3 WPI to 7 WPI. This was correlated with *i)* the development of lymphoid follicles, particularly in HLN early after



infection (1 WPI), *ii*) marked mobilisation of B cells in hepatic parenchyma (1 WPI), and *iii*) high production of various different Ab isotypes observed in the liver and serum. In sheep, the observations of Chauvin *et al.* (1996) were similar. In addition, Poitou *et al.*, (1993) showed systemic eosinophilia which correlated with the early and intense local eosinophilic infiltration also observed in this study. This eosinophil recruitment could be caused by eosinophil chemotactic factors (ECF) detected in *F. hepatica* ES products (Horii *et al.*, 1986).

During experimental rat fasciolosis, the percentage of circulating CD4<sup>+</sup> and CD8<sup>+</sup> T lymphocytes decreased from 1 WPI to 8 WPI (Poitou *et al.*, 1993). During this period, in liver parenchyma, CD4<sup>+</sup> and CD8<sup>+</sup> cell recruitment increased in the area surrounding the fluke migration pathways and this could explain why their numbers decreased in the blood. In sheep, Moreau (1997) also showed that circulating CD4<sup>+</sup> and CD8<sup>+</sup> T lymphocytes decreased during fasciolosis between 3 and 6 WPI. However, in sheep liver, Chauvin *et al.* (1996) observed an increase in the number of CD4<sup>+</sup> T-lymphocytes, and no increase in the number of CD8<sup>+</sup> T-lymphocytes. This difference observed in CD8<sup>+</sup> T-lymphocyte recruitment in hepatic parenchyma between rat (resistant host) and sheep (sensitive host) indicates that these cells may play a role in resistance to the parasite.

Among the most important features of the local humoral responses, we observed a high level of IgM, which correlates with systemic humoral response previously described in the rat (Poitou *et al.*, 1993; Wedrychowicz *et al.*, 1987) and in sheep fasciolosis (Chauvin *et al.*, 1995). IgM antibodies are an indicator of a primary response against an antigen (Takahashi *et al.*, 1990). The persistence, during the entire course of infection, of a high level of IgM covering the fluke tegument might be explained by the sequential secretion of different parasite antigens (Poitou *et al.*, 1992), by a rapid turnover of the outer glycocalyx of the flukes (Hanna *et al.*, 1980a; Duffus *et al.*, 1980), or by a high level of B cells stimulation by carbohydrate epitopes. Glauert *et al.*, (1985) suggest that, as eosinophils do not express Fc $\mu$  receptor (McEwen *et al.*, 1992), this IgM deposition on fluke tegument may inhibit eosinophil access to the parasite. The same IgM responses were noted in other hosts such as sheep (Chauvin *et al.*, 1996) and to other trematodes such as *Schistosoma mansoni* (Khalif *et al.*, 1985). Thus IgM may act as a blocking isotype during fasciolosis.

Another blocking isotype observed in this study is IgG<sub>2c</sub>. This antibody has been described as a blocking factor in immunity to schistosome and in particular in IgG<sub>2a</sub>-mediated eosinophil cytotoxicity (Khalif *et al.*, 1985). The authors suggested that the existence of a

common receptor shared between IgG<sub>2c</sub> and IgG<sub>2a</sub> on the eosinophil surface could be the cause of this blocking effect. In this study, IgG<sub>2c</sub> antibody was also detected at the third WPI in hepatic parenchyma and in HLN, suggesting that *F. hepatica* may enhance ineffective humoral responses by two different mechanisms: one involving IgM which coat the parasite and avoid ADCC (Antibody dependent cellular cytotoxicity), the second involving IgG<sub>2c</sub>, inducing competitive blocking of IgG<sub>2a</sub> receptors on the eosinophil surface. In addition, these antibodies are known to react with T-cell independent antigens (Der Balian *et al.*, 1980) such as carbohydrate molecules. These glycoproteins also induce a polyclonal non specific B cell response which blurs the specific immune response.

IgG<sub>2a</sub> and IgE are considered to be anaphylactic antibodies in the rat (Capron *et al.*, 1977). These antibodies are known to be involved in cooperation with phagocytic cells such as macrophages or eosinophils in ADCC. IgG<sub>2a</sub> monoclonal antibodies directed against schistosomula have been shown to confer highly significant levels of protection against *Schistosoma mansoni* infection (Capron *et al.*, 1983). IgE has also been demonstrated to play a pre-eminent role in eosinophil cytotoxicity against parasitic diseases such as rat schistosomiasis (Capron *et al.*, 1981). In the present work, IgG<sub>2a</sub> antibodies were detected in the liver parenchyma and in HLN as early as 1 WPI. IgE antibodies appeared in the hepatic parenchyma at 2 WPI, suggesting that *F. hepatica* also induces an effective humoral response by producing two effector antibodies, IgG<sub>2a</sub> and IgE, which may play a protective role in fasciolosis depending on the balance between protective and antagonist antibodies.

Among other antibodies which may play a protective role in disease, IgG<sub>1</sub> antibodies are involved in effector mechanisms of acquired resistance and schistosome killing (Capron *et al.*, 1977), IgG<sub>2b</sub> antibodies have lethal activity towards schistosoma *in vitro* in the presence of complement (Fatima *et al.*, 1984), and IgA antibodies are involved in mechanisms implying eosinophils conferring protection against schistosoma (Grezel *et al.*, 1993). Van Milligen *et al.*, (1998), demonstrated that, upon challenge of immune rats with *F. hepatica* in an *ex vivo* gut segment, new excysted juvenile flukes that migrated through the mucosa were coated with IgG<sub>1</sub> and IgG<sub>2a</sub> antibodies and surrounded by eosinophils, which correlated with the expression of protection, suggesting that juvenile flukes are killed by eosinophil-mediated cytotoxic response involving IgG antibodies. In rat liver, the role of these antibodies has not been explored.

In rat fasciolosis, further studies are needed to explore the role of the parasite in regulating the host immune response. Particularly, different cytokines secreted by



lymphocytes and other immune cells in blood, hepatic parenchyma and HLN seem to be important in determining parasite rejection or maintenance. The role of *F. hepatica* in the differentiation of T lymphocytes should be further investigated.

## ACKNOWLEDGEMENTS

We are grateful to Florence Carreras for providing metacercariae and to Jacques Auger for rat handling.

## REFERENCES

- BAÉZA E., POITOU I. & BOULARD C. Influence of pro-inflammatory treatments on experimental infection of rats with *Fasciola hepatica*: changes in serum levels of inflammatory markers during the early stages of fascioliasis. *Research in Veterinary Science*, 1994, 57, 180-187.
- BOULARD C., BOUVRY M. & ARGENTE G. Comparaison de la détection des foyers de fasciolose par test ELISA sur lactoserum et serum et par coproscopie. *Annales de Recherche Vétérinaire*, 1985, 16, 363-368.
- CAPRON A., DESSAINT J. P. & CAPRON M. Effector mechanism in immunity to schistosomes. Immunity in parasite diseases. Les colloques de l'Institut National de la santé et la recherche médicale, 1977.
- CAPRON M., BAZIN H., JOSEPH M. & CAPRON A. Evidence for IgE dependent cytotoxicity by rat eosinophils. *Journal of Immunology*, 1981, 126, 1764-1768.
- CAPRON M., CAPRON A., ABDEL HAFEZ S. K., BAZIN H., JOSEPH M. & PHILIPS, S.M. Immunologic response of athymic rats to *Schistosoma mansoni* infection. II. Antibody-dependent mechanisms of resistance. *Journal of Immunology*, 1983, 131, 1475-1480.
- CHAUVIN A., BOUVET G. & BOULARD C. Humoral and cellular immune responses to *Fasciola hepatica* experimental primary and secondary infection in sheep. *International Journal of Parasitology*, 1995, 25, 1227-1241.
- CHAUVIN A. & BOULARD C. Local immune response to experimental *Fasciola hepatica* infection in sheep. *Parasite*, 1996, 3, 209-215.
- CORDELL J., FALINI B., ERBR W.N., GHOSH A. K., ABDULAZIZ Z., MACDONALD S., PULFORD K.A., STEIN H. & MASON D.Y. Immunoenzymatic labelling of monoclonal antibodies using immune complexes of alkaline phosphatase and monoclonal anti-alkaline phosphatase (APAAP complexes). *Journal of Histochemistry and Cytochemistry*, 1984, 32, 219-229.
- DER BAIAN G. P., SLACK J., CLEVERING B.L., BAZIN H. & DAVIES J.M. Subclass restriction of murine antibodies. III. Antigens that stimulate IgG3 in mice stimulate IgG2c in rats. *Journal of Experimental Medicine*, 1980, 152, 209-218.
- DUFFUS W.P.H. & FRANKS D. *In vitro* effect of immune serum and bovine granulocytes on juvenile *Fasciola hepatica*. *Clinical and Experimental Immunology*, 1980, 41, 430-440.
- FATIMA M., HORTA M. & JUAREZ RAMALHO-PINTO F. Subclasses of rat IgG active in the killing of *Schistosoma mansoni* *in vitro* and *in vivo*. *Journal of Immunology*, 1984, 133, 3326-3332.
- GLAUERT A.M., LAMMAS D.A. & DUFFUS W.P. Ultrastructure observation on the interaction *in vitro* between bovine eosinophils and juvenile *Fasciola hepatica*. *Parasitology*, 1985, 91, 453-470.
- GREZEL D., CAPRON M., GRZYCH J.M., FONTAINE J., LECOCQ J.P. & CAPRON A. Protective immunity induced in rat schistosomiasis by a single dose of the Sm28GST recombinant antigen: effector mechanisms involving IgE and IgA antibodies. *European Journal of Immunology*, 1993, 23, 454-460.
- HANNA R.E.B. *Fasciola hepatica*: glycocalyx replacement as a possible mechanism for protection against host immunity. *Experimental Parasitology*, 1980, 50, 103-114.
- HORII Y., FUJITA K. & OWHASHI M. Partial purification and characterization of eosinophil chemotactic factors from soluble extract of *Fasciola hepatica* species. *American Journal of Veterinary Research*, 1986, 47, 123-126.
- KHALIFE J., CAPRON M., GRZYCH J.M., BAZIN H., & CAPRON A. Fc gamma receptors on rat eosinophils: isotype-dependent cell activation. *Journal of Immunology*, 1985, 135, 2780-2784.
- MASAKE R., WESCOTT R.B., SPENCER G.R. & LANG B.Z. The pathogenesis of primary and secondary infection with *Fasciola hepatica* in mice. *Veterinary Parasitology*, 1978, 15, 763-769.
- MC EWEN B.J. Eosinophils: a review. *Veterinary Research Communications*, 1992, 16, 11-44.
- MEEUSEN E., LEE C.S., RICKARD M.D., & BRANDON M.R. Cellular responses during liver fluke infection in sheep and its evasion by the parasite. *Parasite Immunology*, 1995, 17, 37-45.
- MOREAU E. *Interactions lymphocytes-antigènes parasitaires au cours de la fasciolose à Fasciola hepatica* Linnée, 1758, chez le mouton. Paris, Paris XII-Val De Marne (1997).
- Oldham G. Immune responses in rats and cattle to primary infections with *Fasciola hepatica*. Research in Veterinary Science, 1985, 39, 357-363.
- PAILLER S., PUYGAUTHIER-TAUBAS D., BONNIN A., MARX-CHELMA C., CAMERLYNK P., THOANNES H. & PINON J.M. Caractérisation isotypiques des anticorps spécifiques dans la distomatose humaine à *Fasciola hepatica*. *Médecine et Maladies Infectieuses*, 1990, 20, 177-181.
- PEPIN M., CANNELLA D., FONTAINE J., PITTET J.C. & LE PAPE A. Ovine mononuclear phagocytes *in situ*: identification by monoclonal antibodies and involvement in experimental pyogranulomas. *Journal of Leukocyte Biology*, 1992, 51, 188-198.
- POITOU I., BAÉZA E. & BOULARD C. Humoral and cellular immune responses in rats during a primary infestation with *Fasciola hepatica*. *Veterinary Parasitology*, 1992, 45, 59-71.



- POITOU I., BAÉZA E. & BOULARD C. Kinetic responses of parasite-specific antibody isotypes, blood leukocyte pattern and lymphocyte subsets in rats during primary infestation with *Fasciola hepatica*. *Veterinary parasitology*, 1993, 49, 179-190.
- TAKAHASHI Y., MIZUNO N., UNO T., AISAKA A. & ARAKI T. A spectrum of antibody response with time after *Trichinella spiralis* infection in rats. *Journal of Parasitology*, 1990, 76, 230-239.
- VAN MILLIGEN F.J., CORNELISSEN J.B., HENDRIKS I.M., GAASENBEEK C.P. & BOKHOUT B.A. Protection of *Fasciola hepatica* in the gut mucosa of immune rats is associated with infiltrates of eosinophils, IgG<sub>1</sub> and IgG<sub>2a</sub> antibodies around the parasites. *Parasite Immunology*, 1998, 20 (6), 285-292.
- WEDRYCHOWICZ H. & TURNER K. Antibody isotypes involved in local and systemic humoral responses of rats to primary and secondary infection with *Fasciola hepatica*. *Acta Parasitologica Polonica*, 1987, 32, 369-389.

Reçu le 23 février 1999  
 Accepté le 8 novembre 1999